

# ACTUALITZACIÓ EN CIRURGIA TORÀCICA

2a edició

Divendres,  
11 de febrer  
de 2022

**Organitza:**

Servei de Cirurgia Toràcica de  
l'Hospital Universitari MútuaTerrassa



**Hospital Universitari**  
**MútuaTerrassa**



UNIVERSITAT DE  
BARCELONA

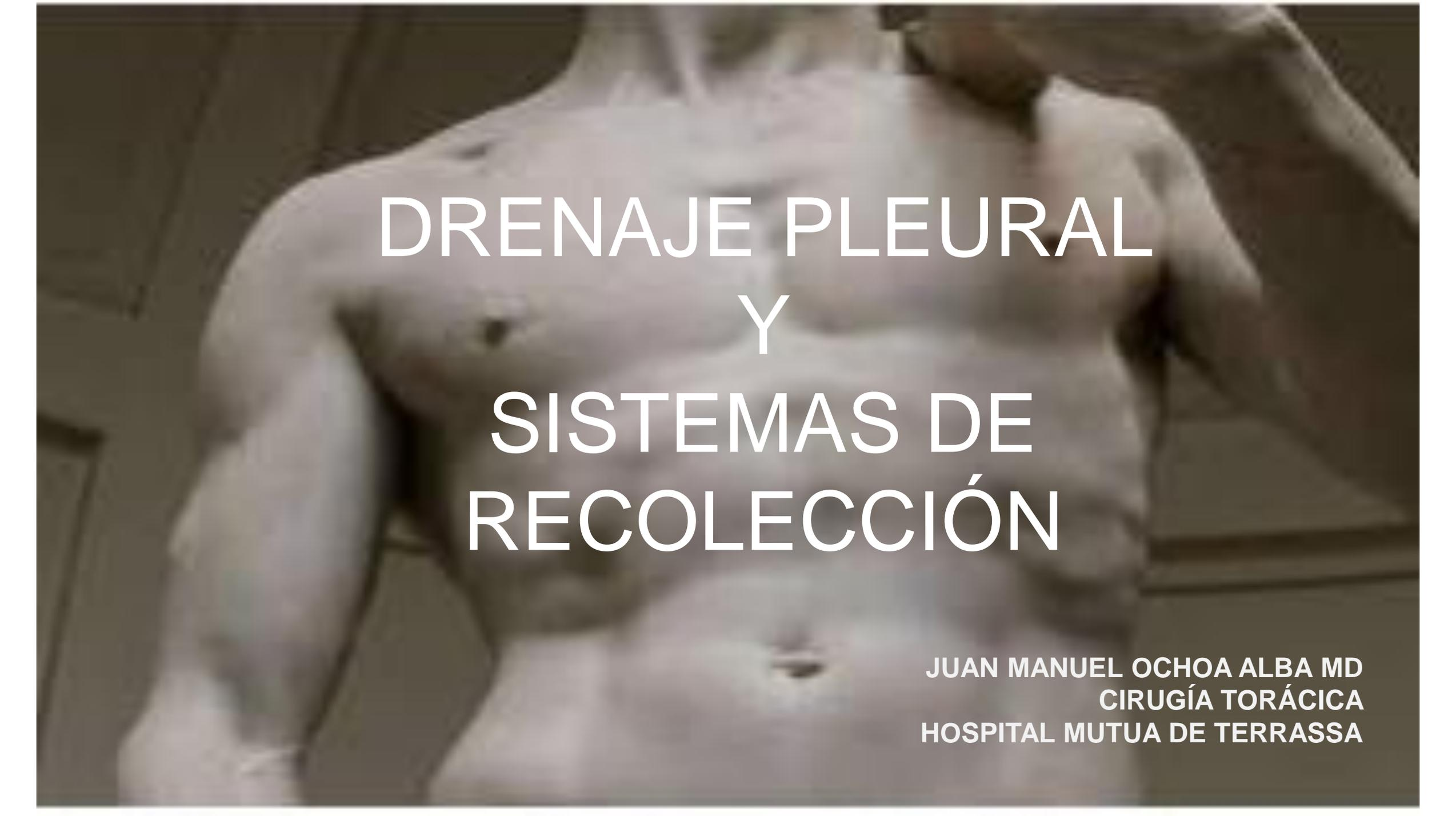

An anatomical illustration of a human torso, showing the chest and abdominal regions. The illustration is in a dark, muted color palette, possibly sepia or dark brown. The text is overlaid on the chest area.

# DRENAJE PLEURAL Y SISTEMAS DE RECOLECCIÓN

JUAN MANUEL OCHOA ALBA MD  
CIRUGÍA TORÁCICA  
HOSPITAL MUTUA DE TERRASSA



## **DRENAJE PLEURAL**

- ANATOMÍA
- TIPOS
- TÉCNICA

## **SISTEMAS DE RECOLECCIÓN**

- ANALÓGICOS
- DIGITALES

# ANATOMÍA



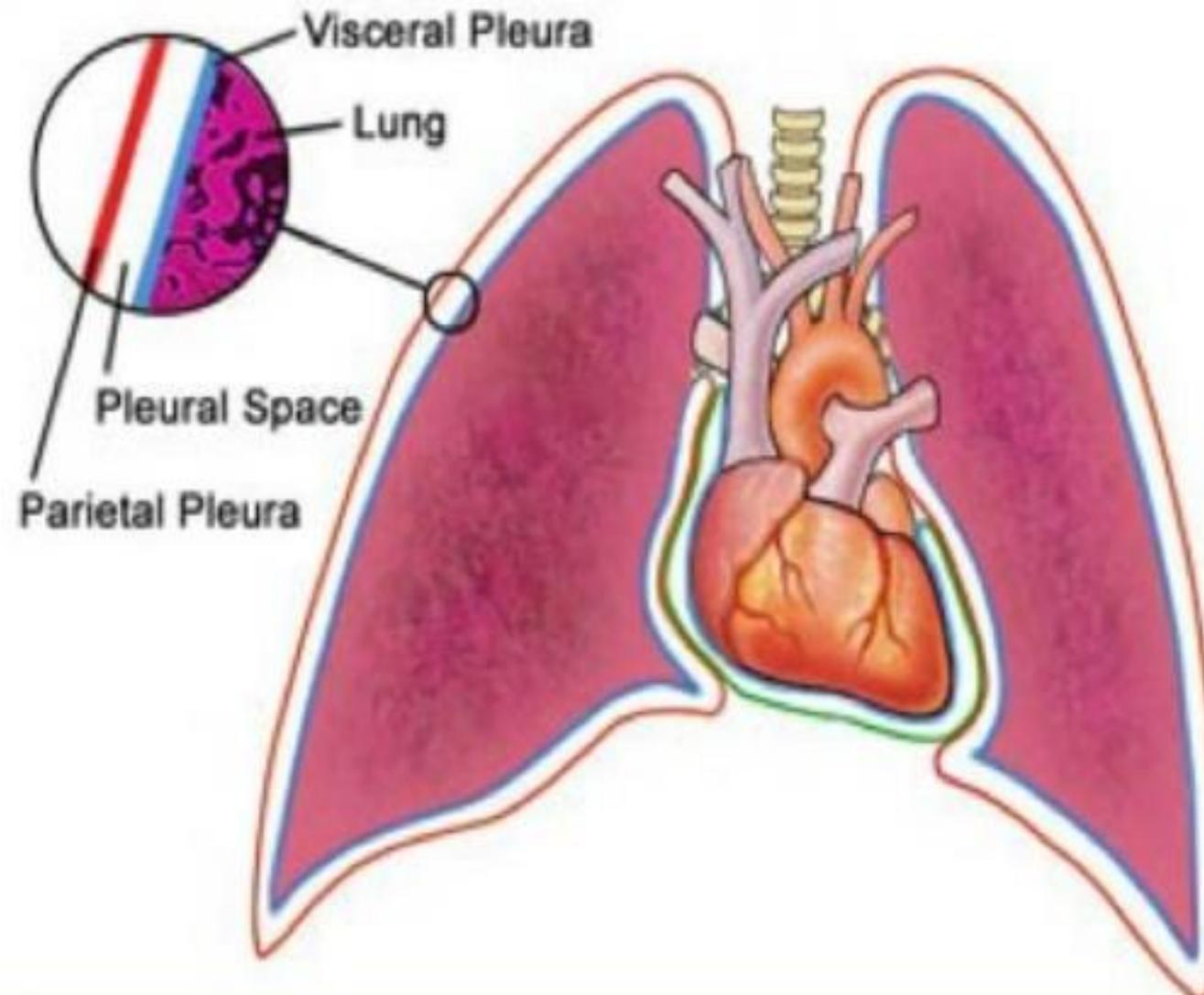

# ANATOMÍA



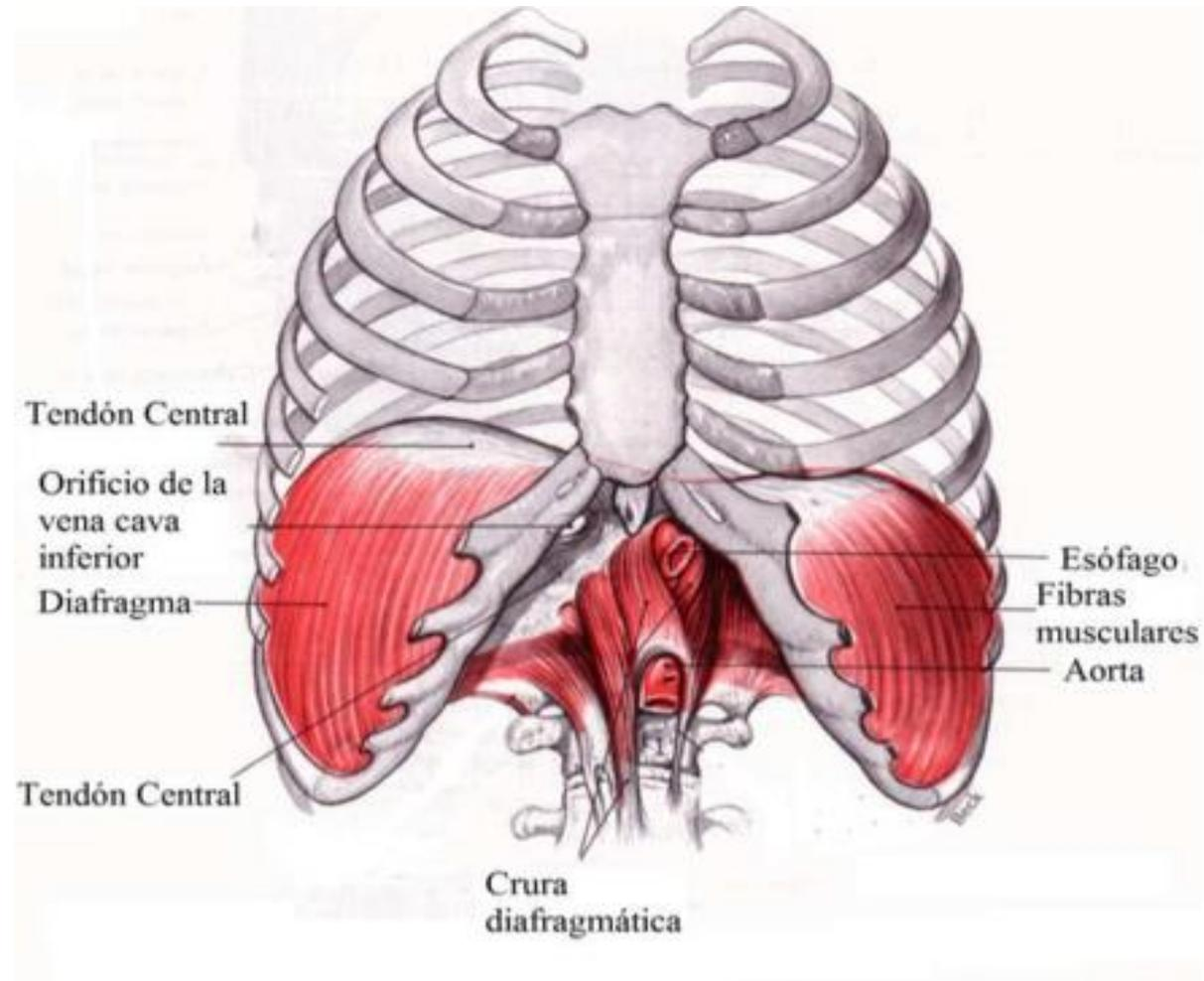

# ANATOMÍA



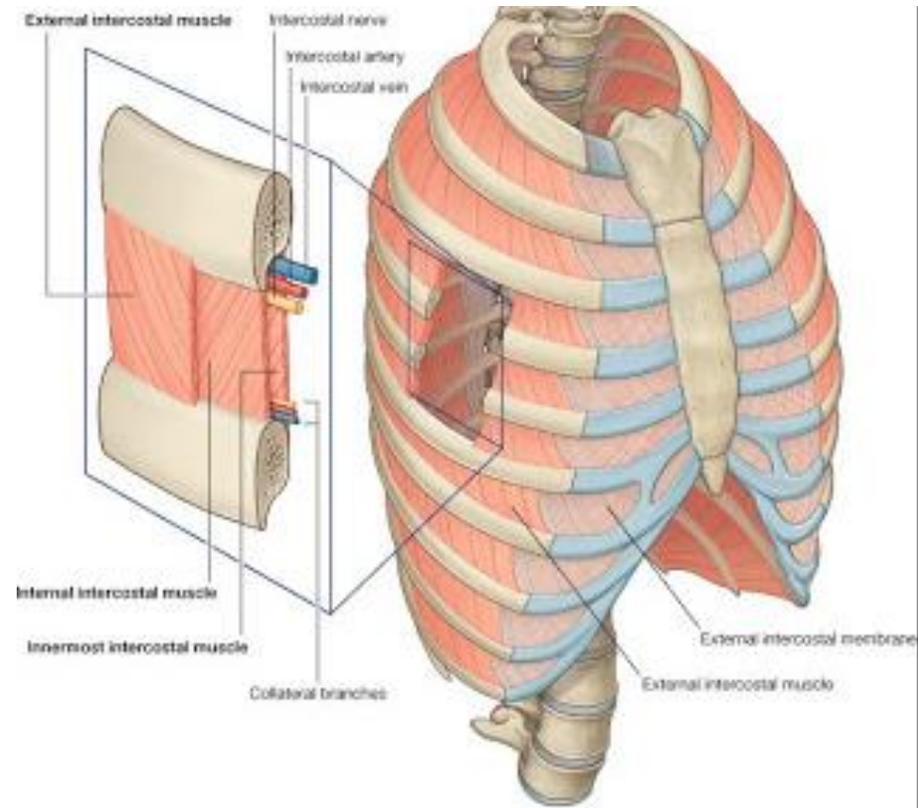

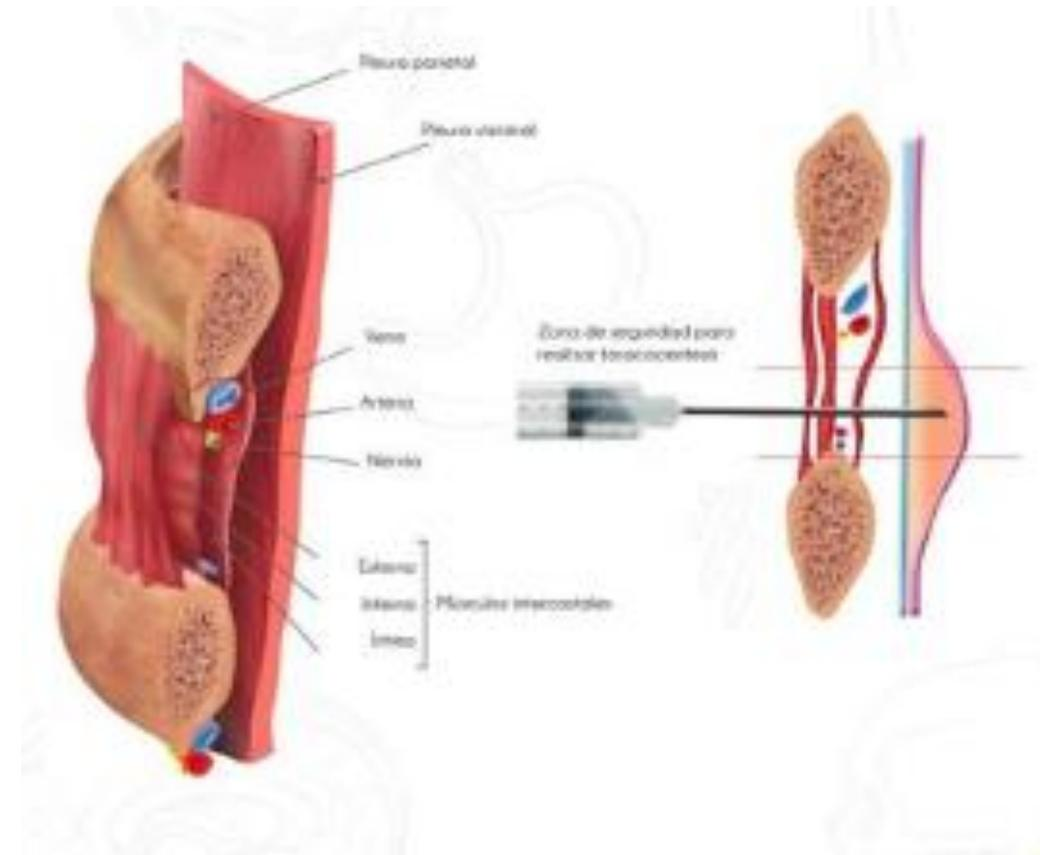

# ANATOMÍA



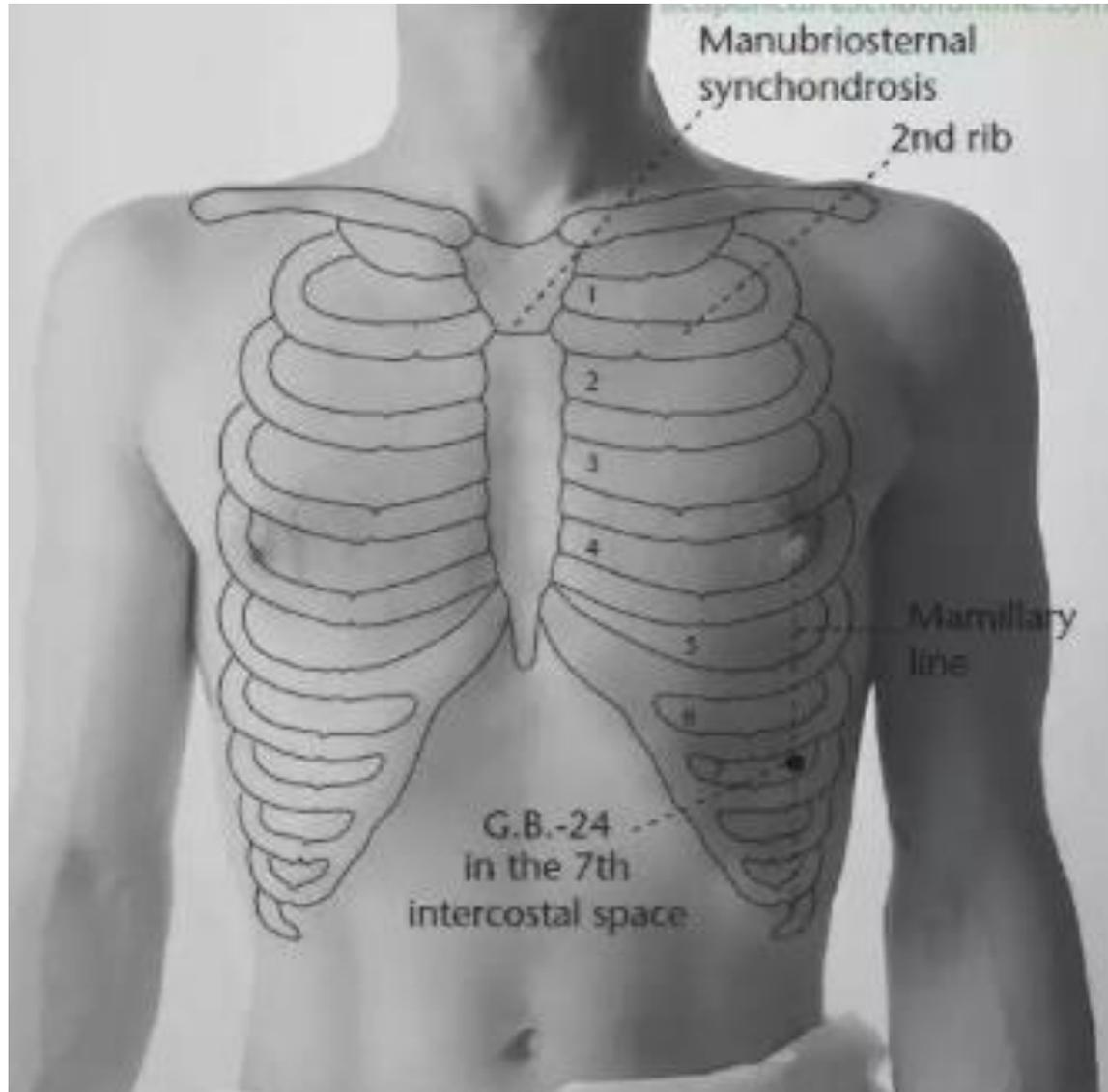

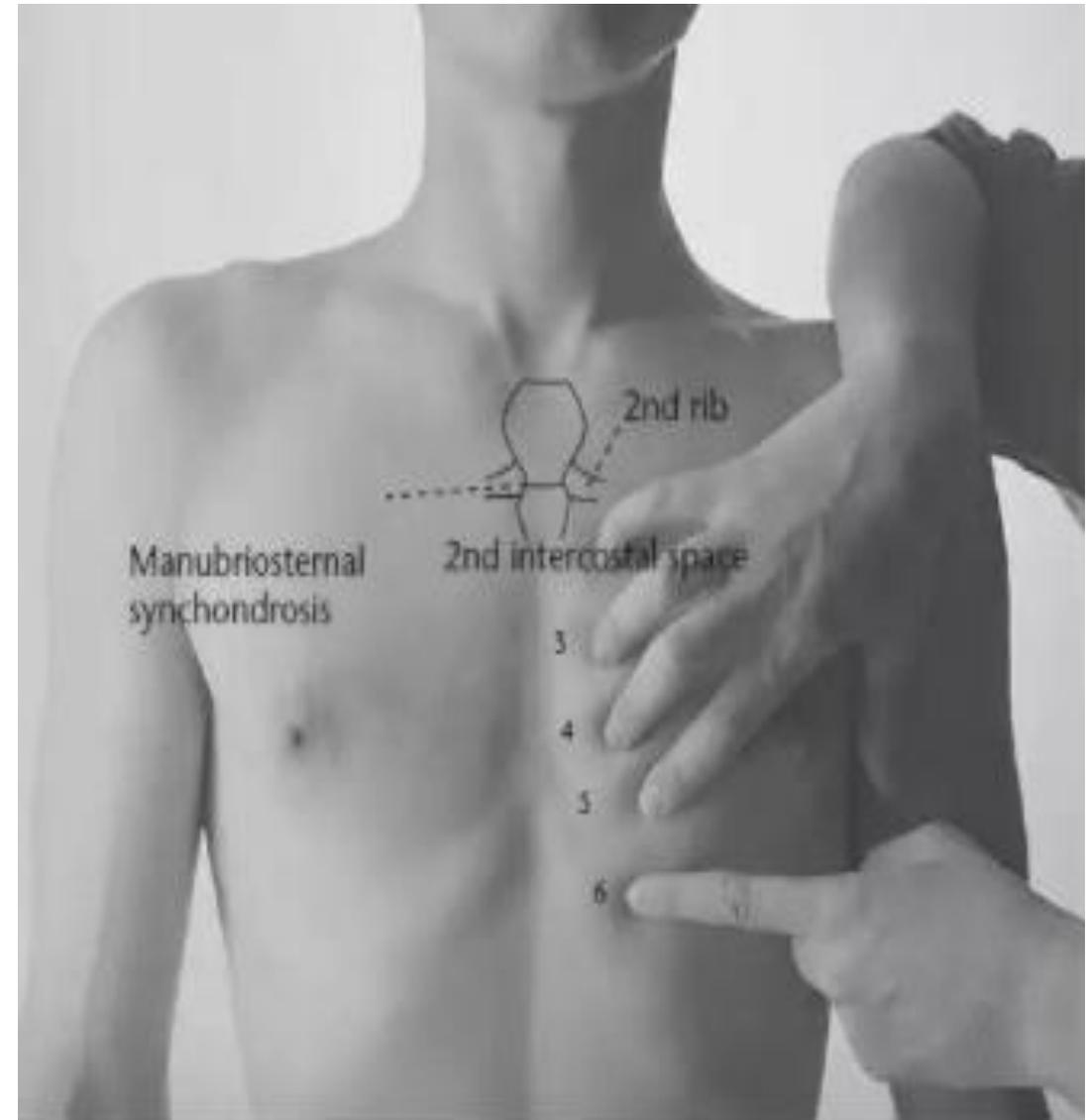

# TIPOS DE DRENAJE

- TEMPORALES  
FINOS (PLEURECATH, PIGTAIL 6-12 Fr)  
GRUESOS (ARGYLE, COOK 20-36 Fr)
- PERMANENTES  
FINOS (PLEURX)  
GRUESOS (SONDA TIPO FOLEY)

# TEMPORALES FINOS



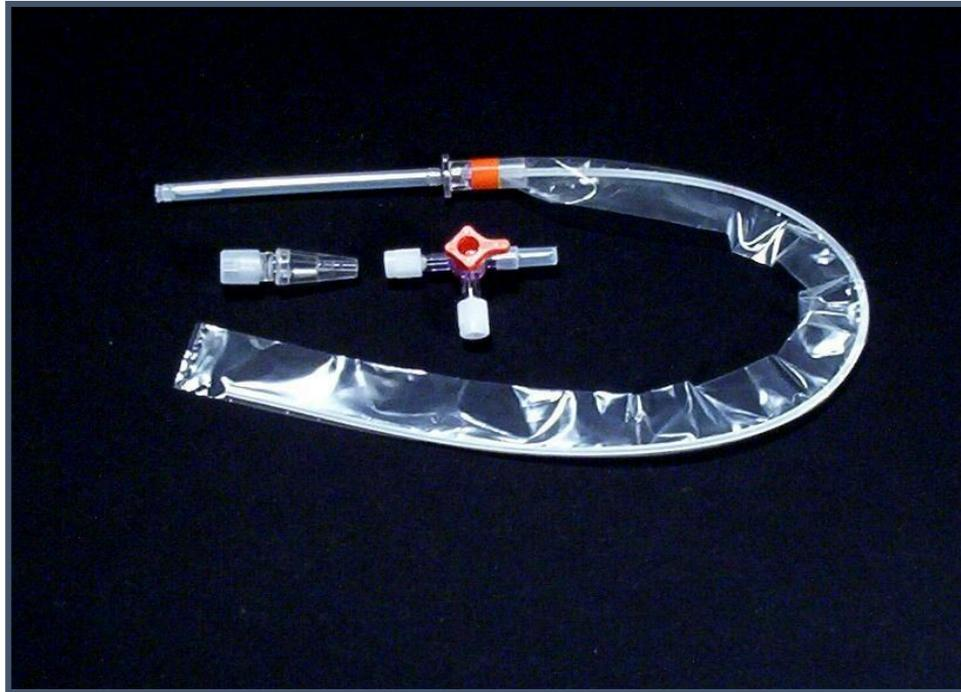

PLEURECATH



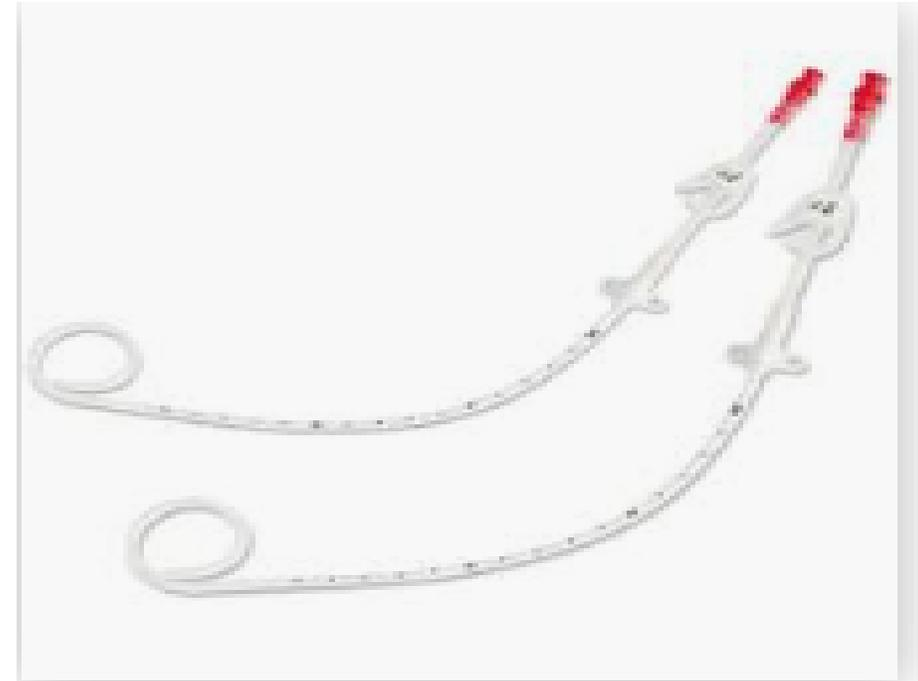

TIPO PIGTAIL

# TEMPORALES GRUESOS

CON sistema de trócar



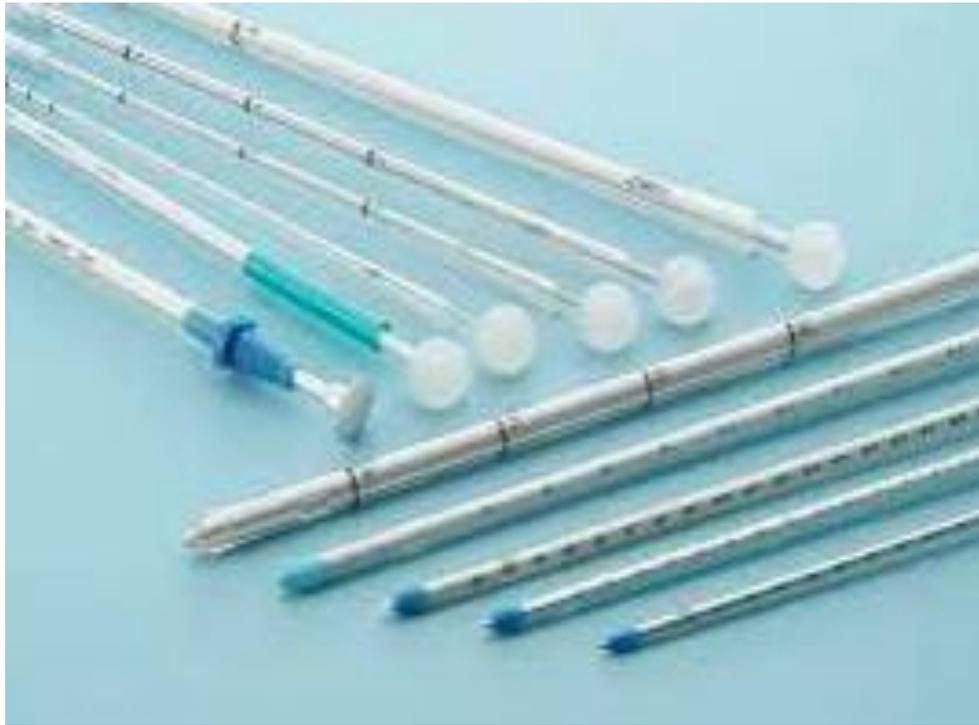

SIN sistema de trócar  
(para colocación con técnica  
Seldinger)



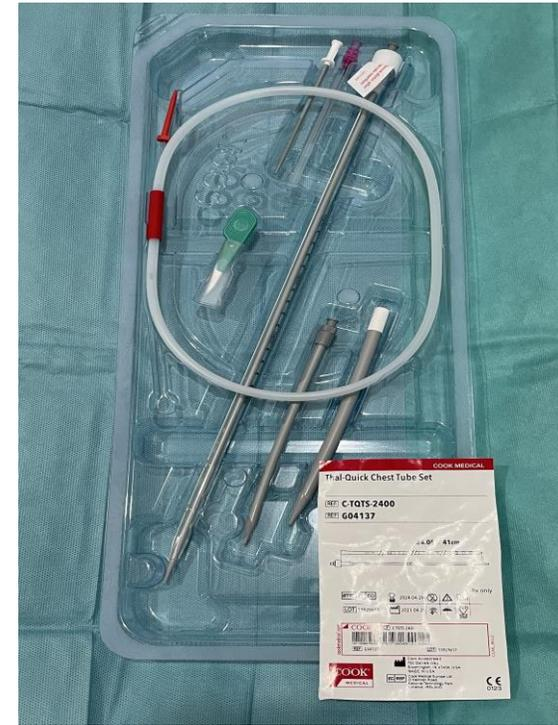

# PERMANENTES FINOS



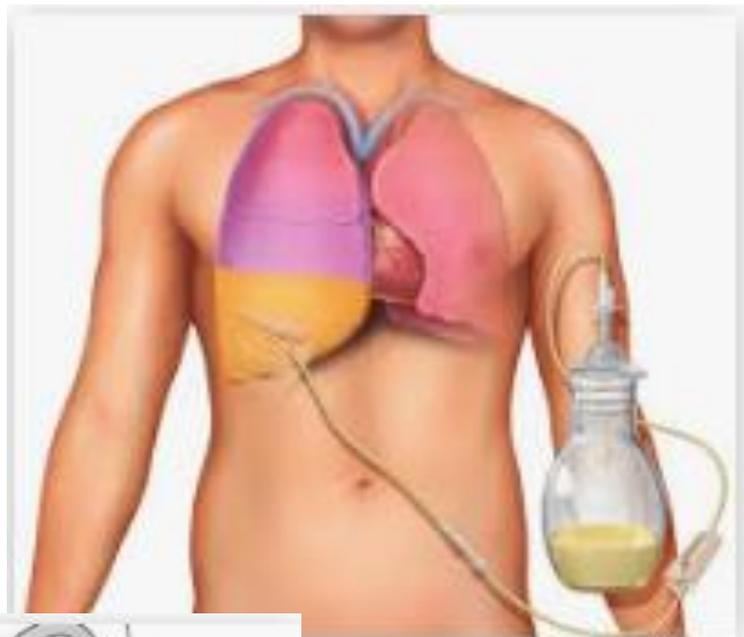

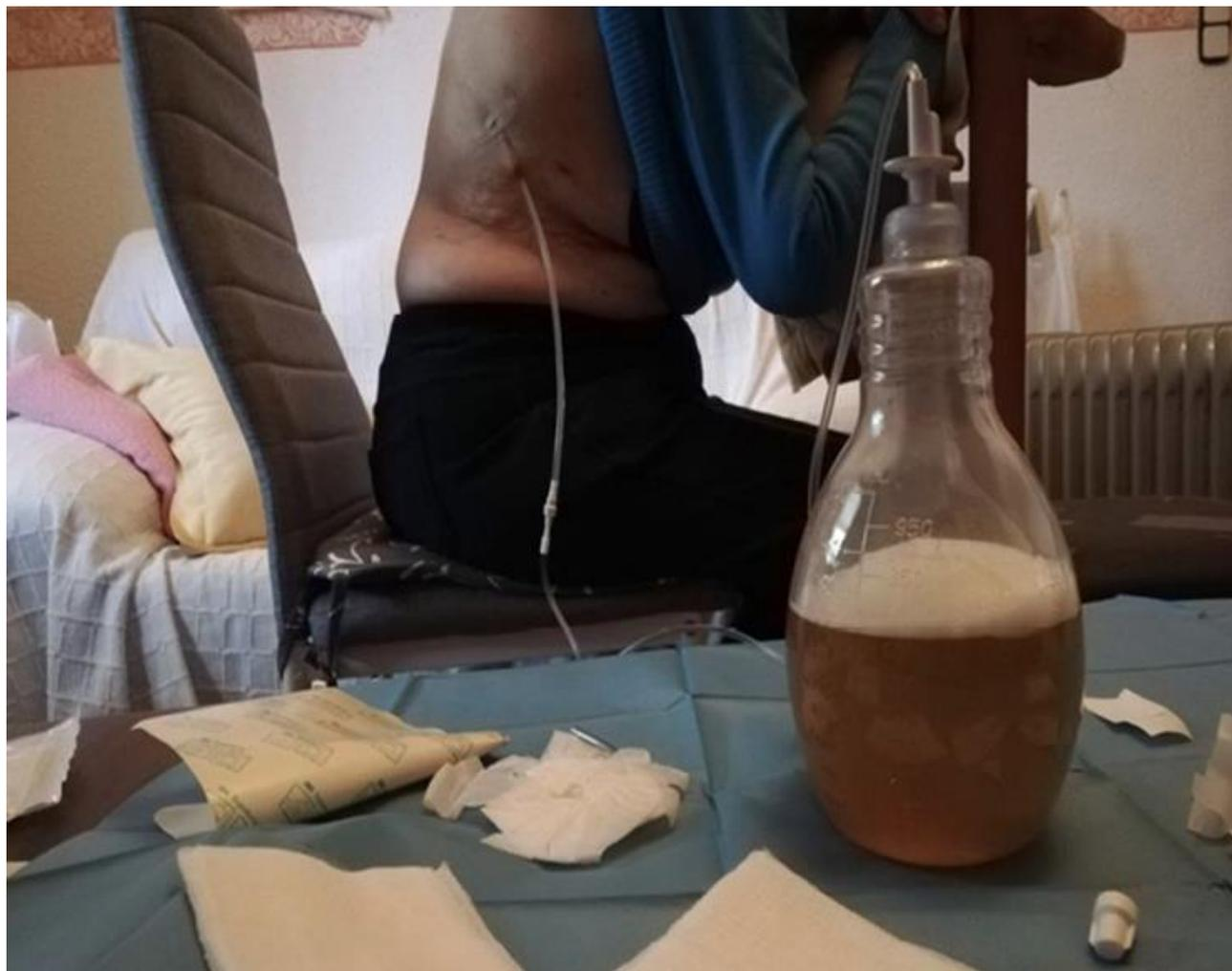

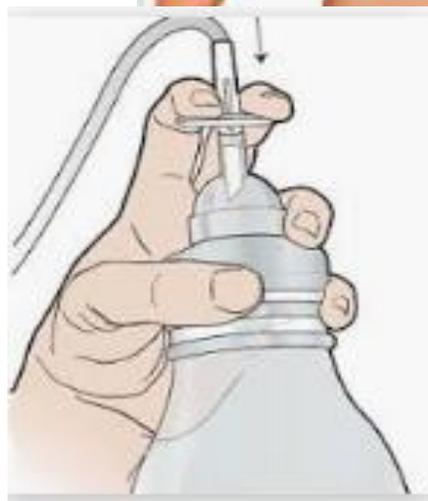

# PERMANENTES GRUESOS



# ¿DÓNDE PONERLO?



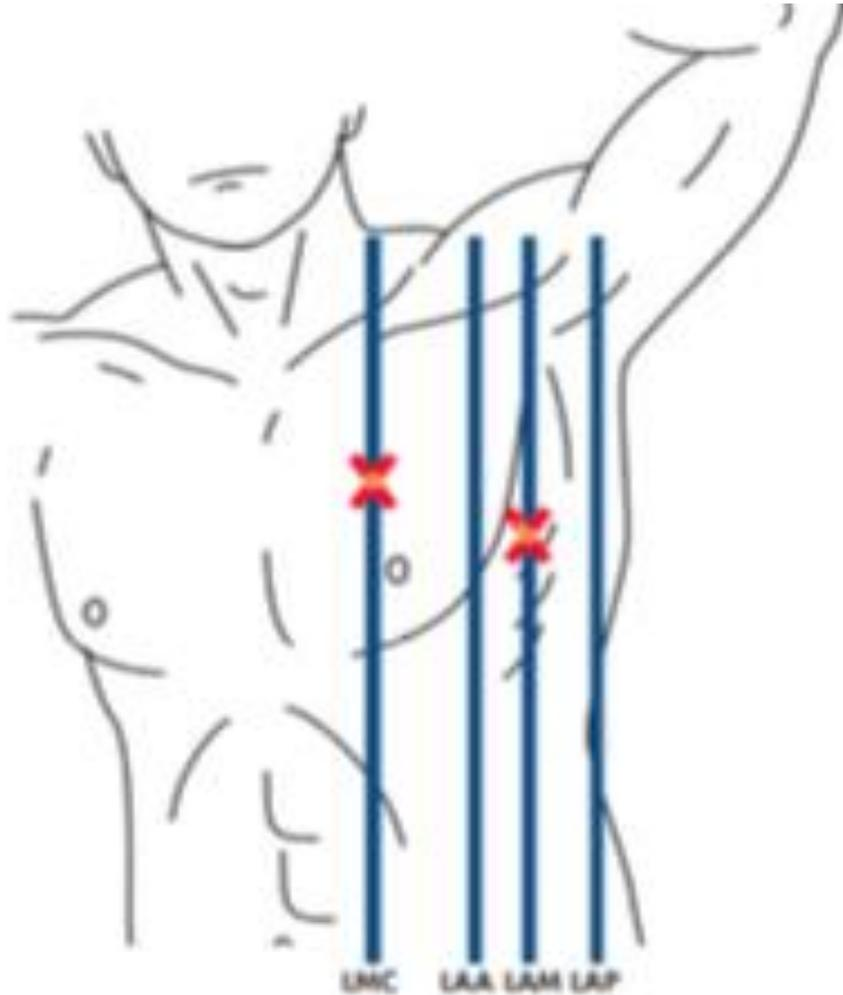

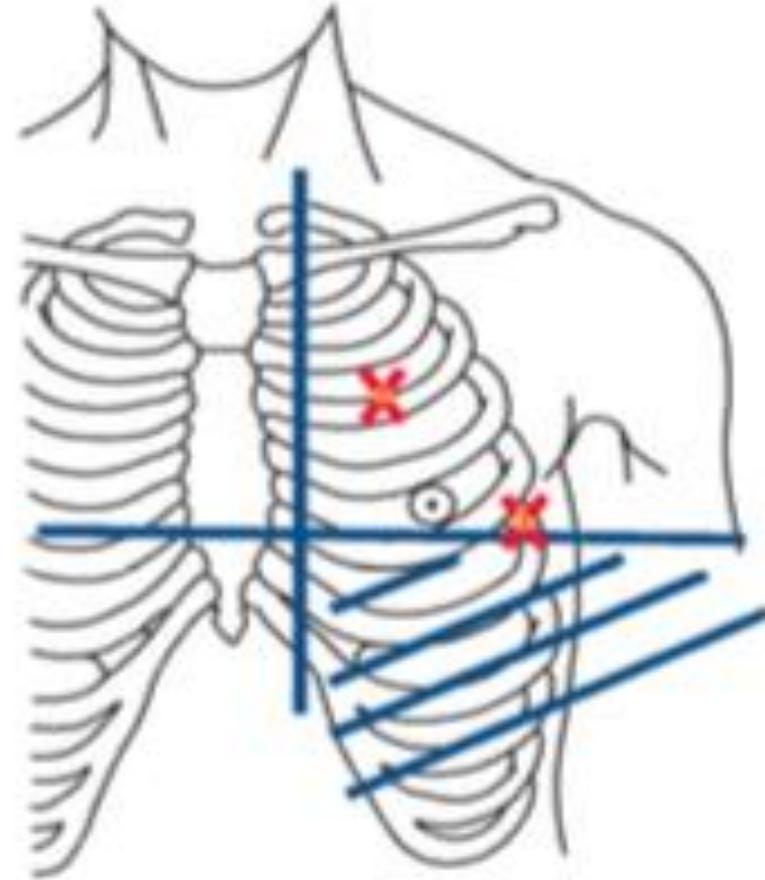

# TÉCNICA



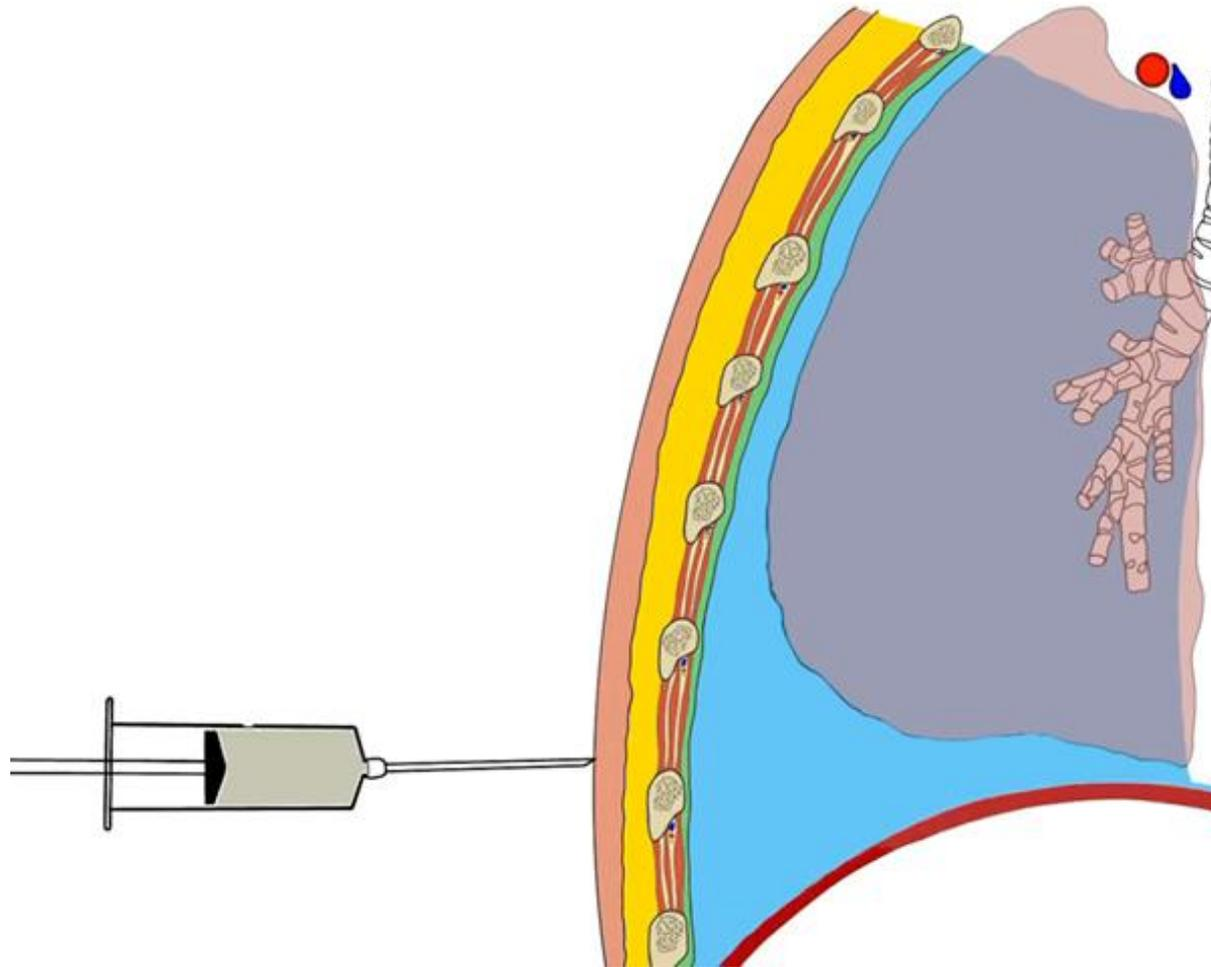

# LOCALIZACIÓN DE LA CÁMARA



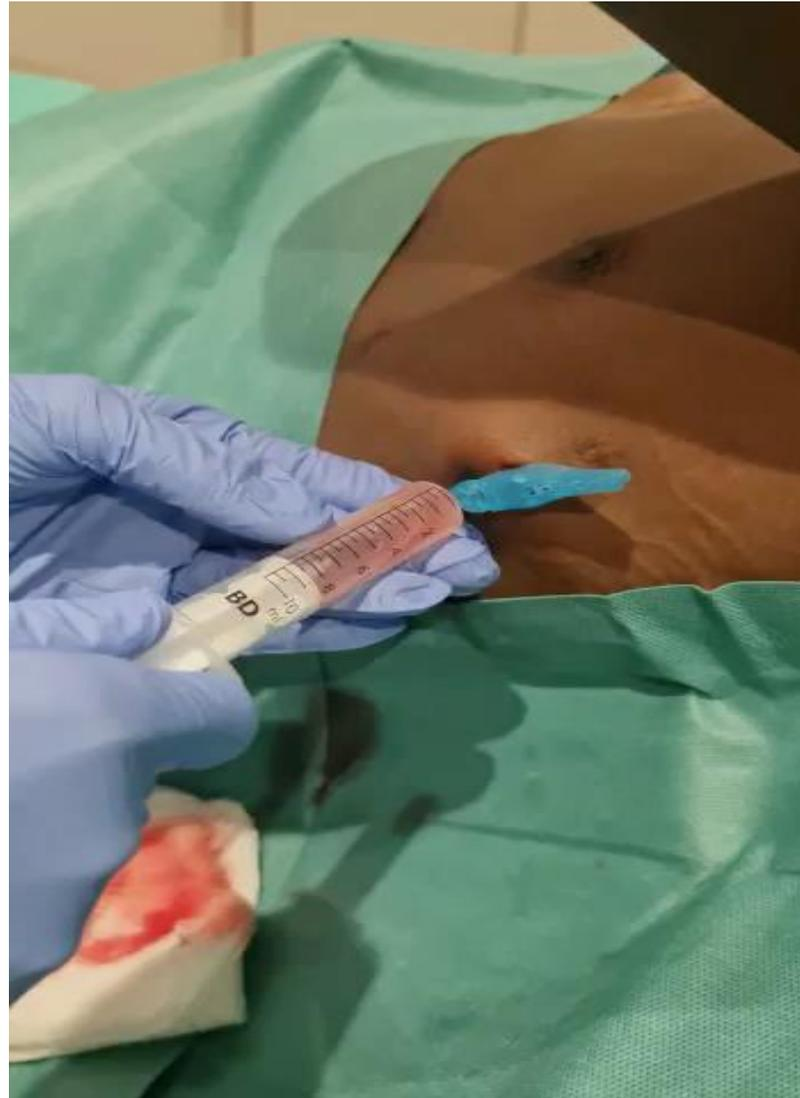

# ANESTESIA



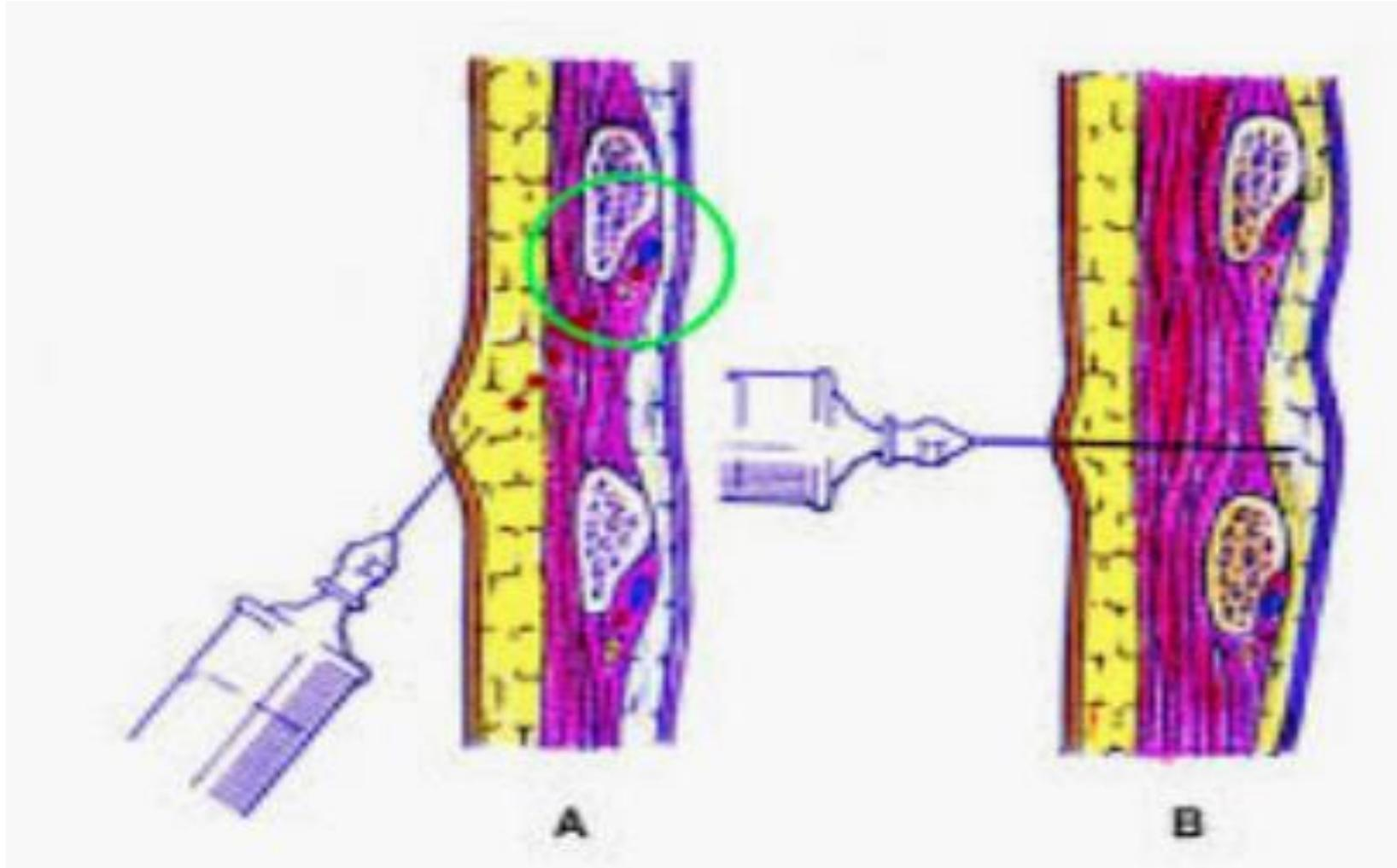

# ANESTESIA



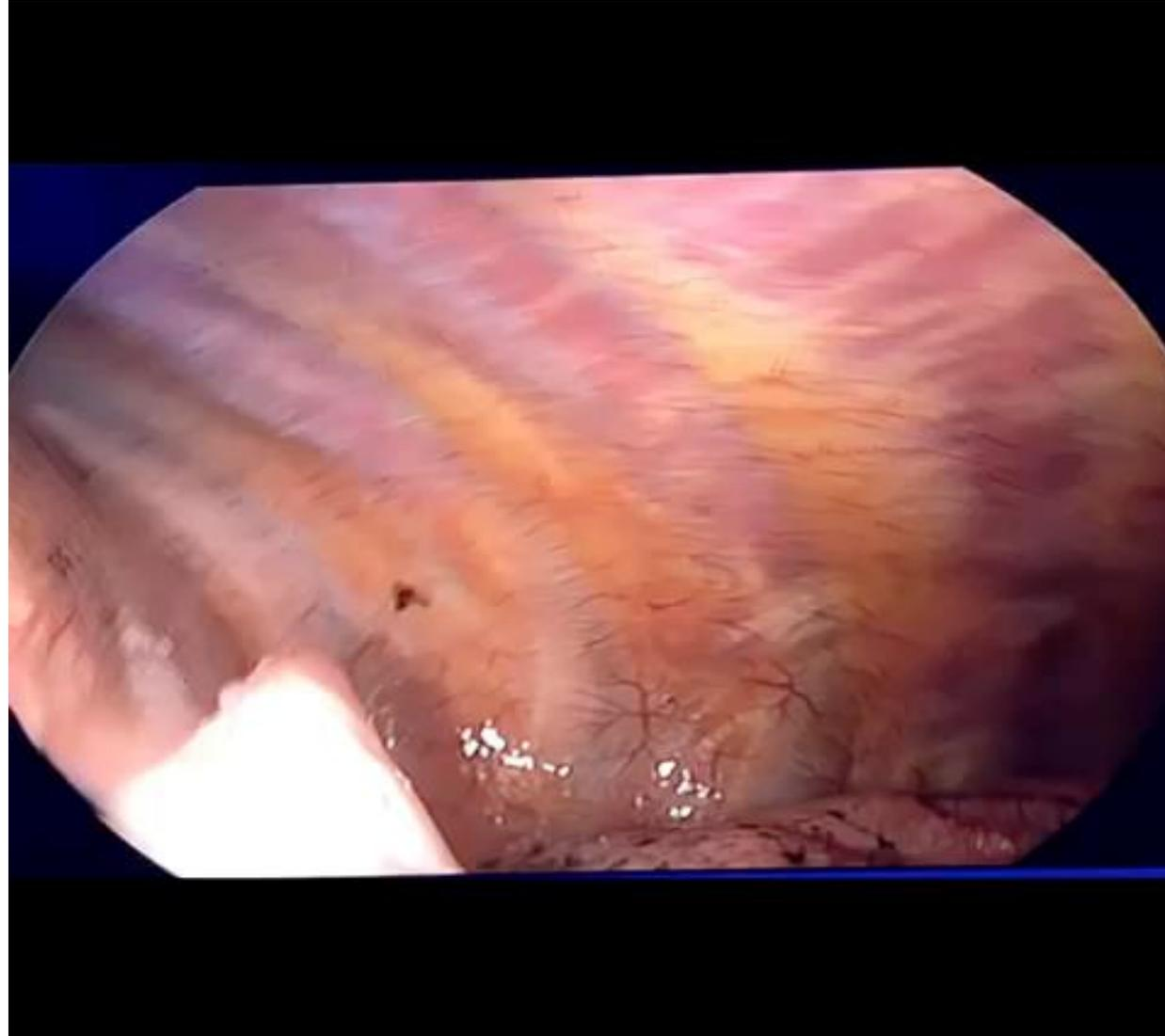

# TEMPORALES FINOS



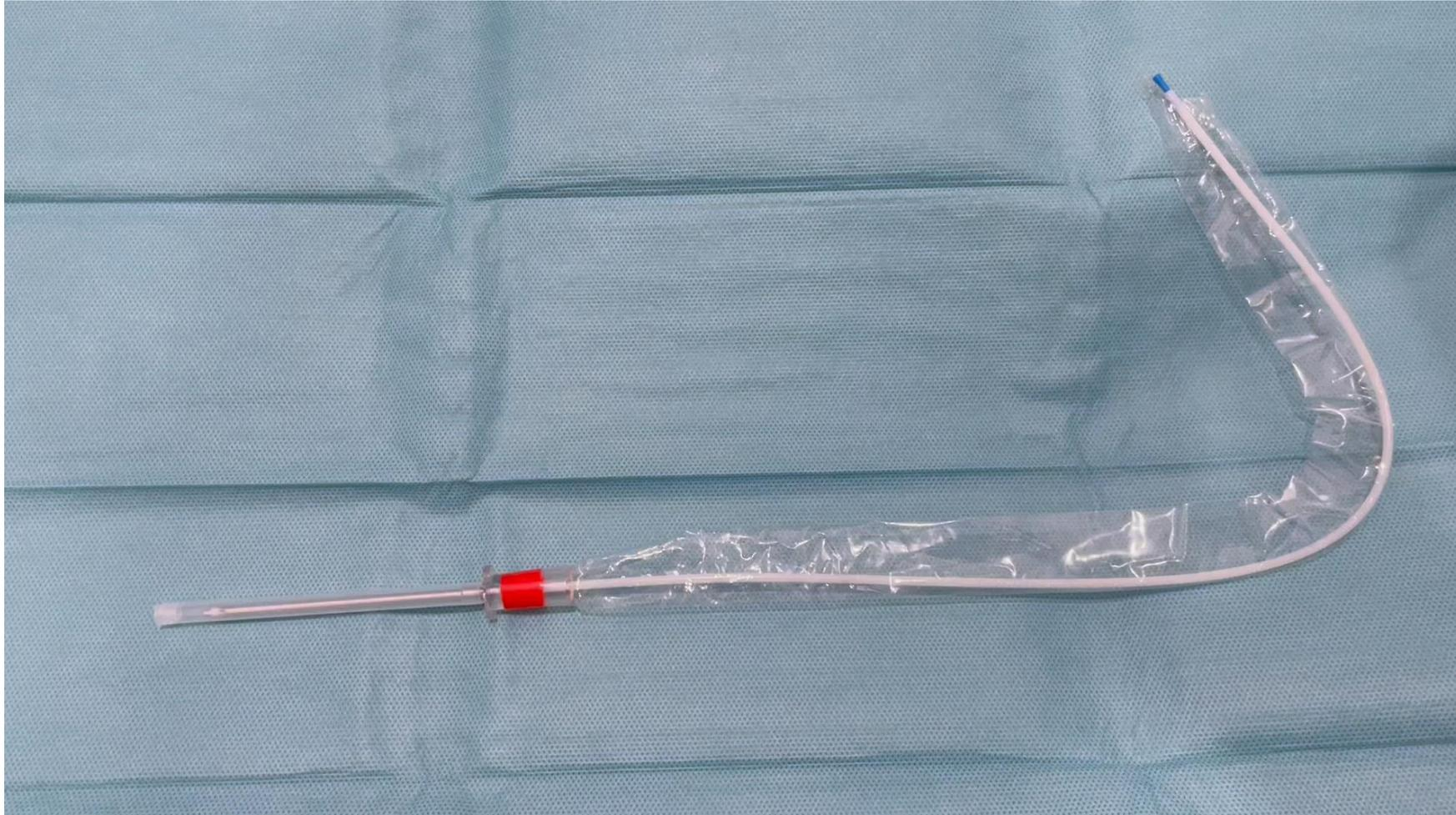

# TEMPORALES FINOS



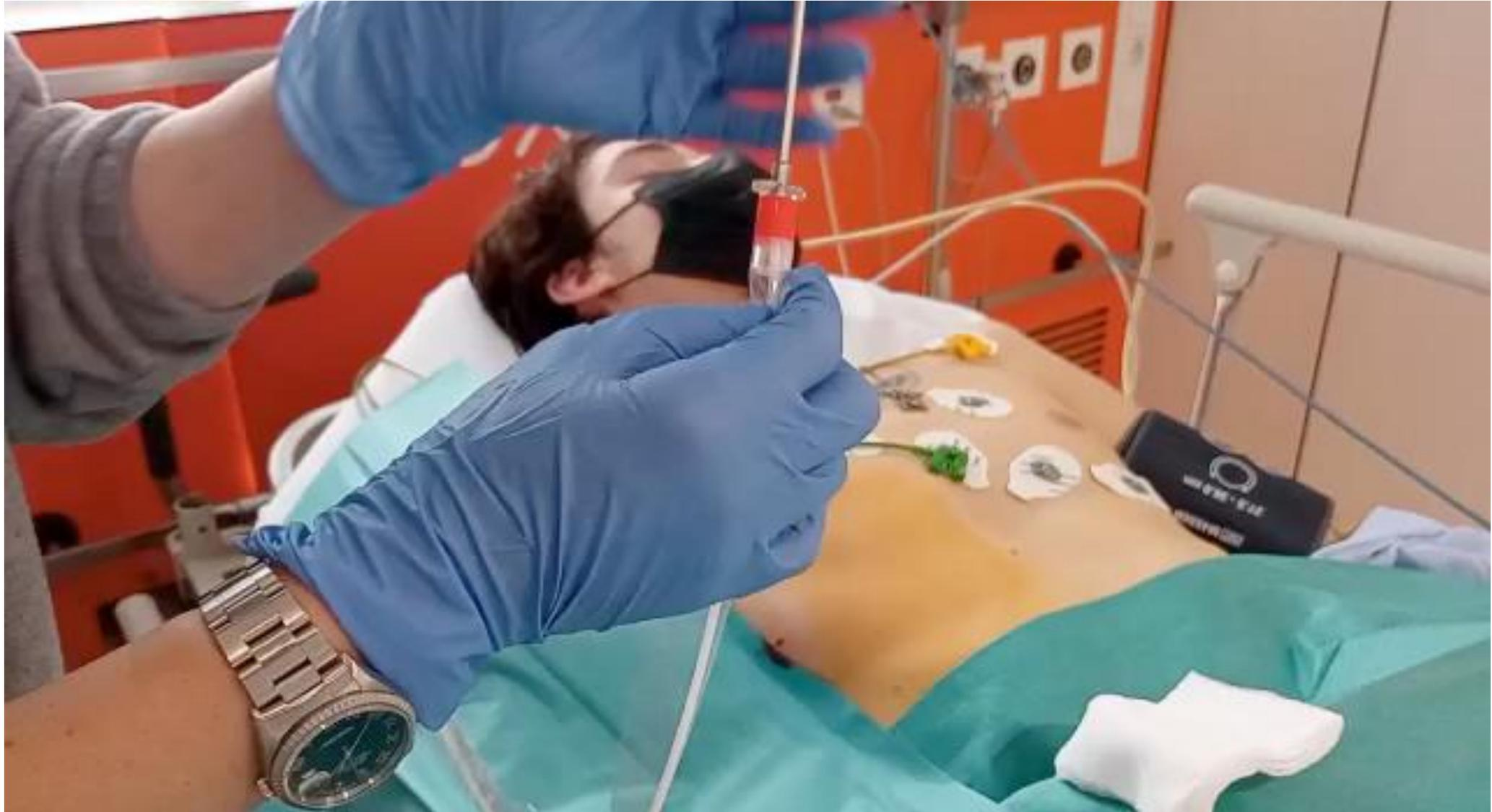

# TEMPORALES GRUESOS



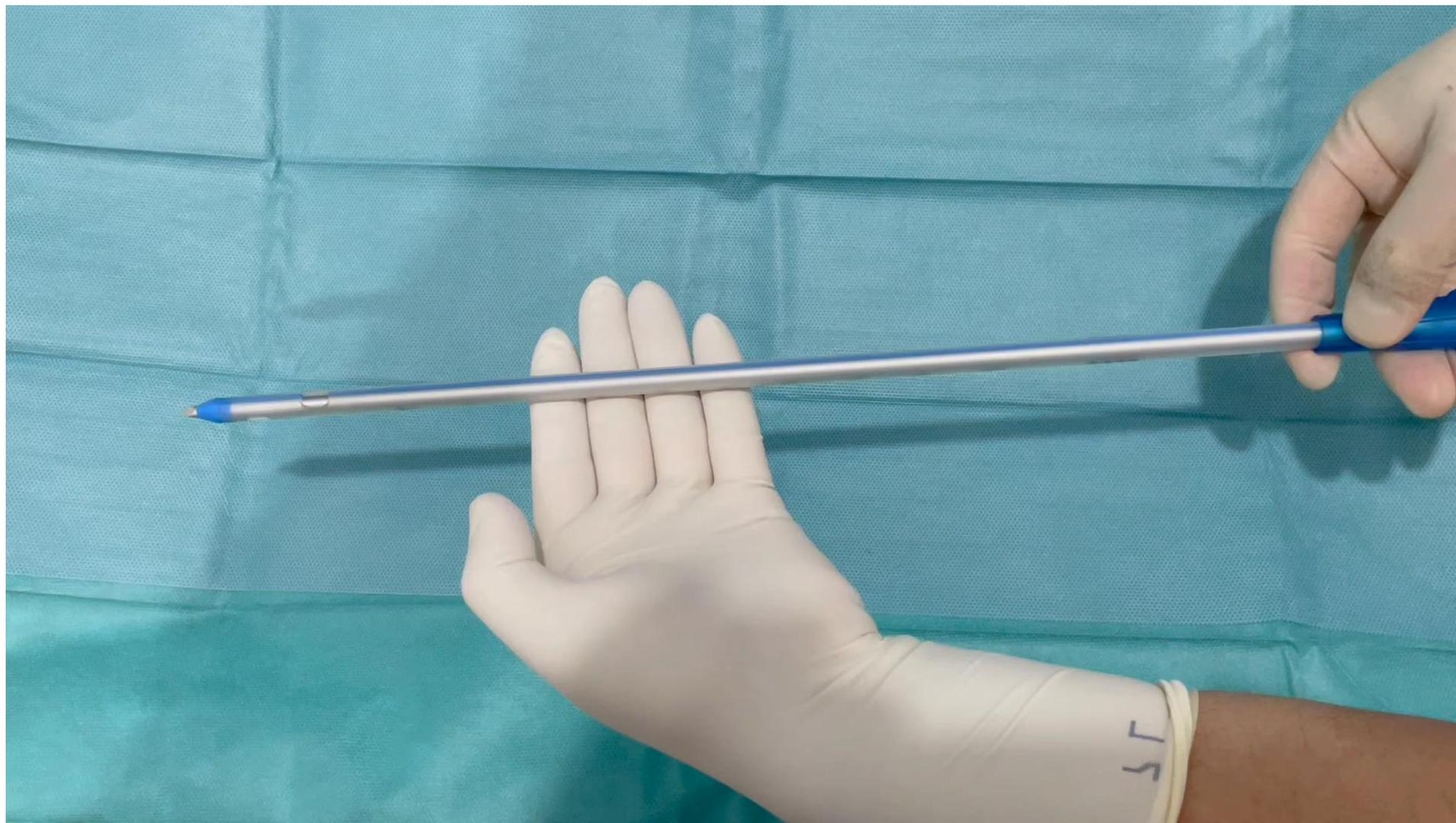

# TEMPORALES GRUESOS

**ASEPSIA Y ENTALLADO**

# RX DE CONTROL



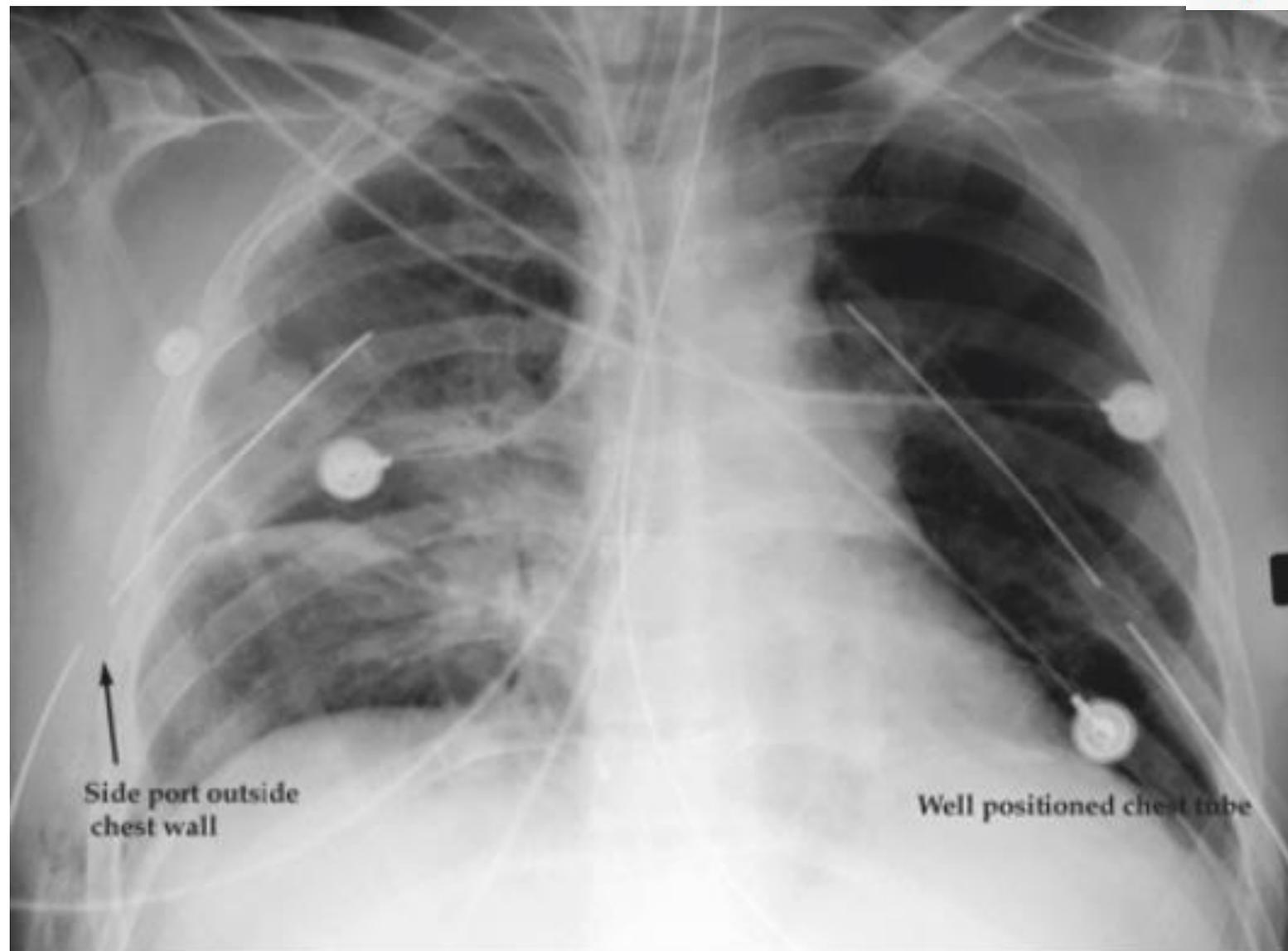

# SISTEMAS DE RECOLECCIÓN



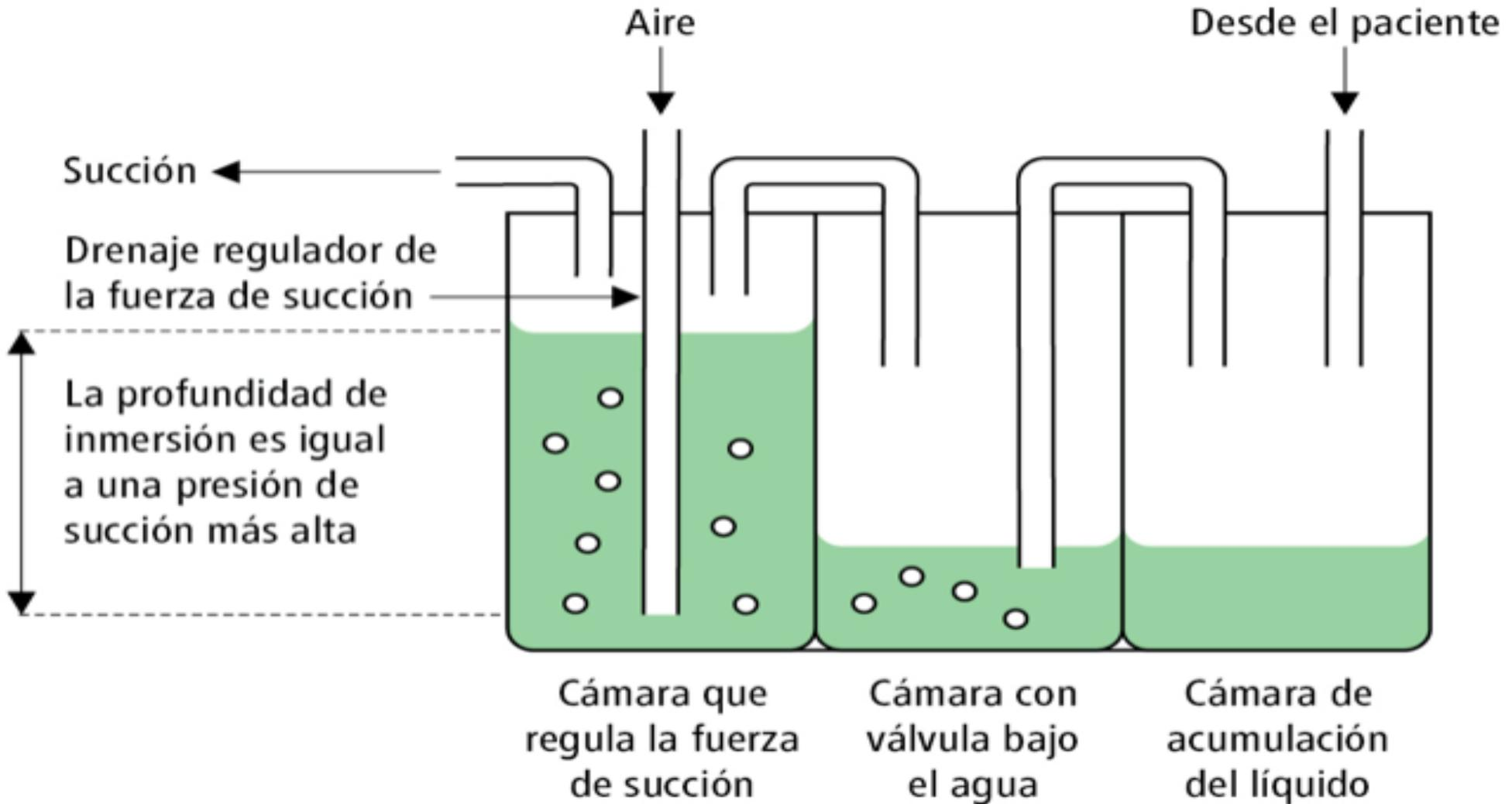

# TIPO

# ANALÓGICO



# TIPO

## ANALÓGICO

HÚMEDOS (PLEUR-EVAC)



SECOS



# TIPO

# ANALÓGICO



# ESPECIAL PARA NEUMONECTOMÍA

# TIPO

# DIGITAL



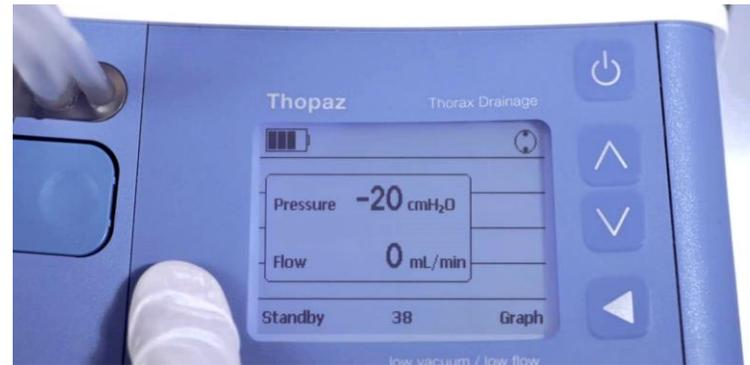

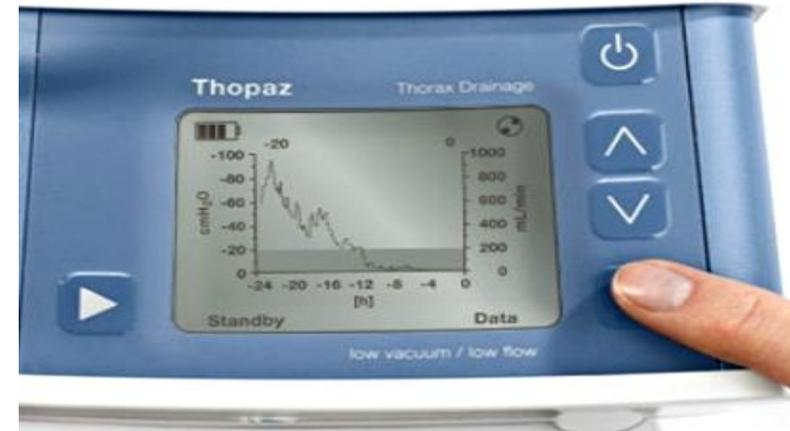

# TIPO

# DIGITAL



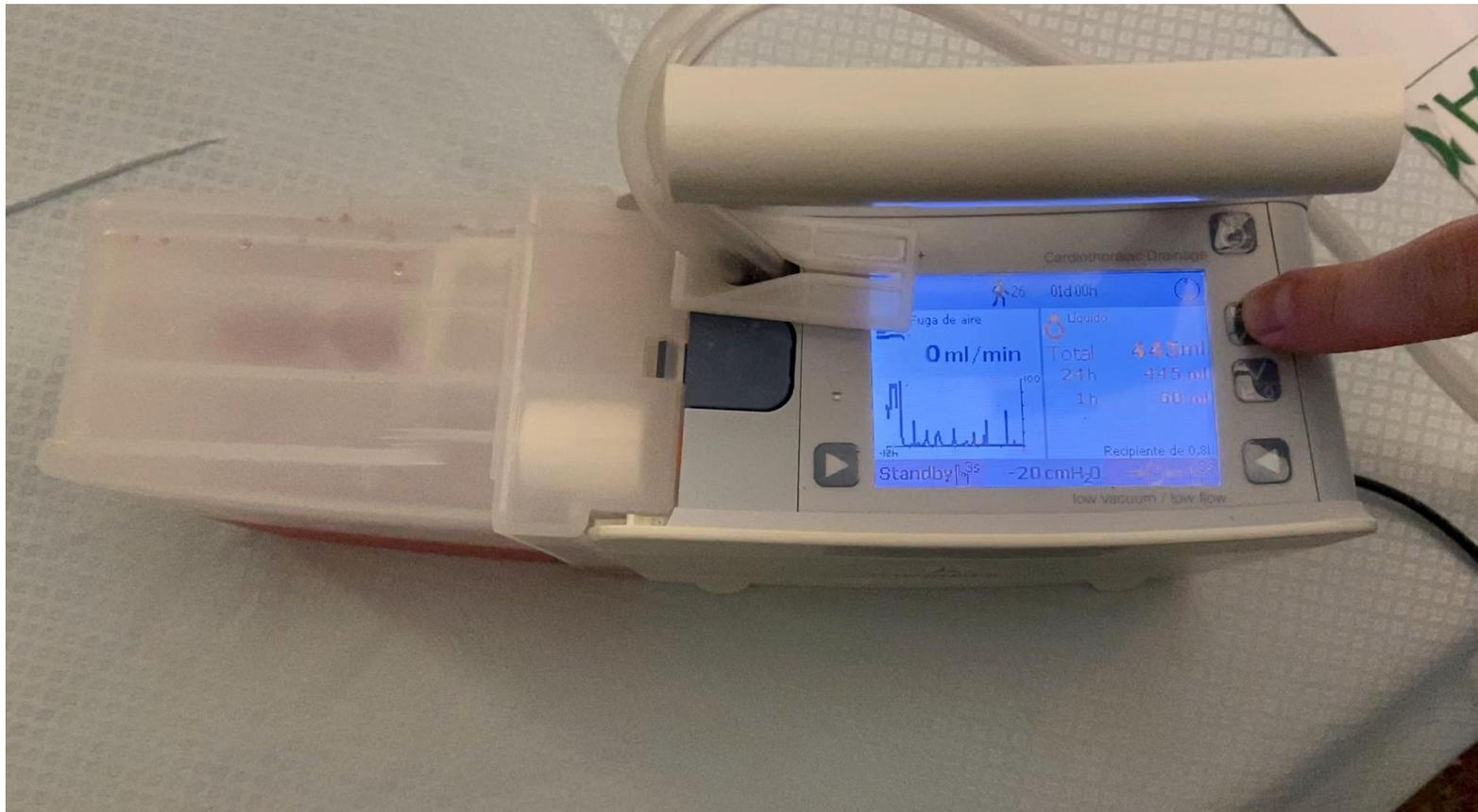

# TIPO

# DIGITAL



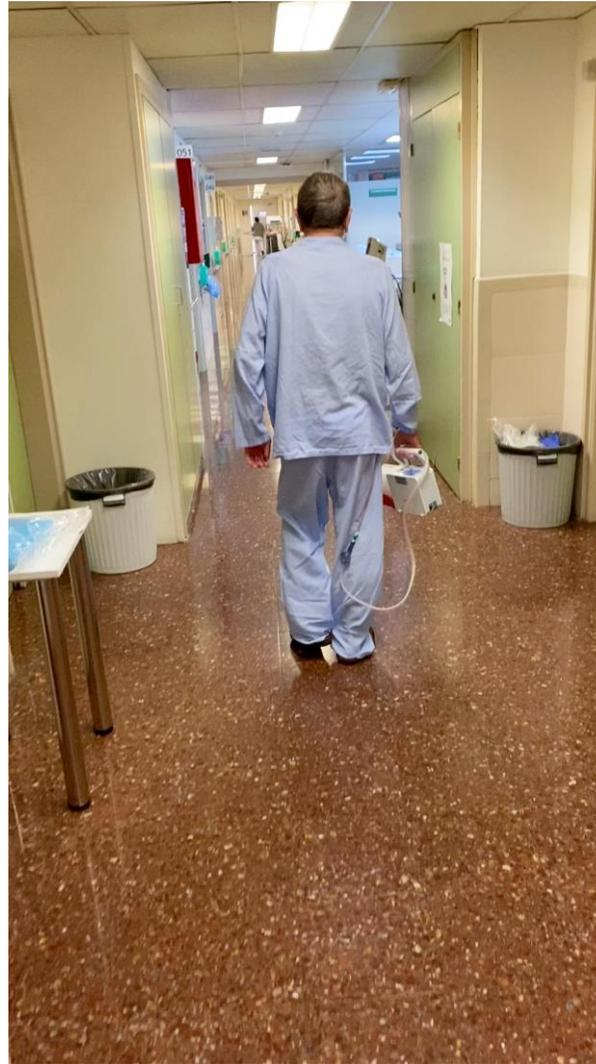

# GRACIAS